





Effect of Perfluorooctanoic Acid on Kidney Function in Diabetic and Non-Diabetic Male Guinea Pigs

Zahraa K Al-Aaraje^{*1}, Siti Nur F Muhsain², Raghad N Al-Saadi³

¹Department of Pathology and Poultry Diseases, College of Veterinary Medicine, University of Karbala, Karbala, Iraq, ²Faculty of Pharmacy, Universiti Teknologi MARA, Cawangan Pulau Pinang Campus, Malaysia, ³Department of Pathology and Poultry Diseases, College of Veterinary Medicine, University of Baghdad, Baghdad Iraq

*Correspondence:

zahraa.kadim1207b@covm.uobaghdad.edu.iq Received: 31 July 2023 Revised: 21 September 2023 Accepted: 24 October 2023 Published: 28 December 2023

https://doi.org/10.30539/ijvm.v47i2.1515



This article is an open access distributed under the terms and conditions of the Creative Common Attribution License (CC BY 4.0)

Cite:

Al-Aaraje ZK, Muhsain SNF, Al-Saadi RN. Effect of perfluorooctanoic acid on kidney function in diabetic and non-diabetic male guinea pigs. Iraqi J. Vet. Med. 2023;47(2):73-80.

ABSTRACT

Perfluorooctanoic acid (PFOA) is a synthetic fluor-surfactant chemical used widely in products that resist oil, heat, grease, stains, and water. It is also used in producing other fluoropolymers. The main sources of exposure to PFOA are water, soil, and animal-origin food (meat, fish, and dairy products). The aim of this study to evaluate the renal function following oral gavage of sub-lethal dose of PFOA in diabetic and non-diabetic guinea pigs. The experiment run for 4 weeks, total of 40 male guinea pigs, (Cavia porcellus), were randomly selected and grouped into four equal groups. The first group (G1) served as the negative control; 2nd group (G2) alloxan induced diabetic, 3rd group (G3) non-diabetic was exposed to PFOA at 100 mg/kg BW orally/daily and 4th Group (G4) was diabetic guinea pig exposed to PFOA at 100 mg/kg BW orally/daily. Serum creatinine and histopathological alterations in the kidney tissue were evaluated. Serum creatinine concentrations were significantly increased (P<0.05) in G3 and G4 exposed to PFOA. High serum creatinine levels were suggesting impairment in kidney function. Impaired kidney function was confirmed through histopathological changes such as glomerular atrophy, severe necrosis, and degeneration of renal tubular epithelium in guinea pigs that received PFOA in G3 and G4. In conclusion, the results confirmed that PFOA was associated with renal damage and elevated creatinine concentrations in diabetic and non-diabetic animals since PFOA itself can contribute to diabetes.

Keywords: perfluorooctanoic acid, guinea pigs, renal toxicity, diabetes

INTRODUCTION

The perfluoroalkylated substances (PFAS) are a large group of chemical compounds that consist of a completely fluorinated hydrophobic alkyl chain with different carbon atoms (from 4 - 16 carbon atoms) and a hydrophilic end (1). The most prominent member among the perfluoroalkylated substances is perfluorooctanoic acid (PFOA) with eight carbon chain (2). Perfluorooctanoic acid used in industrial sites and commercial products as carpeting, clothing, fire-fighting foam, non-stick cookware and fast-food packaging (3, 4). Perfluorooctanoic acid is also used for the production of fluoropolymer, as surface treatment agents, and for the synthesis of other fluorinated polymers (5). Manufacturing and industrial sites that discharge PFOA into wastewater are considered as the major contamination source in environment (6). Despite phasing out of PFOA production in North America and Europe, the developing counties of Asia, Africa, and Latin America are still producing PFOA. In addition, China is considered the largest fluorochemical producer and consumer in the world (7, 8). In recent years, there is an increase in concern about the potential harmful effects of PFOA and its salts on both the environment and living organisms (9, 10). Researchers revealed that PFOA accumulate mainly in the kidney and causes nephrotoxicity with impairment kidney functions (6). Moreover, diabetes (DM) is one of the health conditions which can be caused by Perfluorooctanoic acid (PFOA) (11).

The toxicokinetic of diverse PFAS members are influenced by their chemical composition, chain length and branching (12). PFOA is easily absorbed orally, as well as inhalation and cutaneous routes (13). Animal studies have found that both long- and short-chain PFAS are rapidly absorbed when given orally to the animal model. In toxicokinetic studies, substances are evaluated based on the time that required for 50% of the chemical to fall of its initial concentration half-life (t 1/2). For example, the rate of absorption in the digestive tract of rats has been calculated to be < 2 h. Notably, female rats absorbed PFOA at a rate faster than in male rats about 1.1 h vs. 10 h. The mechanisms underlying the differences in toxicokinetics variables between males and females is unknown, but it is supposed to include hormonal variations influencing the absorption of these chemical materials (14) PFOA is easily absorbed following oral exposure and is mostly preset in liver, kidney and blood of rats. It can easily cross the bloodplacenta barrier and pass to the fetus, where it is mainly present in the liver (15). PFAS bind to the serum albumin and proteins in plasma such as gamma globulin, transferrin, alpha-globulin, beta-lipoproteins alpha-2and macroglobulin in both rat and human plasma, but the affinity for albumin to binding in rats is more than in human (16, 17). The absorbed PFAS distributed extensively from plasma into the soft tissues. The variance in PFAS plasma half-lives between species is most likely due to changes in the density, nature and the activity of renal tubular organic anion transporters (OATs) among species, as well as the differences in affinity of PFAS (17, 18). PFOA is not broken down within the body (not metabolized) (19, 20). PFAS are mostly excreted in urine, with minor levels expelled in the feces and in breast milk. The elimination half-life of PFAS compounds has shown to be quicker in females than in males rats (14) The association between serum PFOA and diabetes prevalence was documented (21). Based on the biodegradability and bioaccumulation properties of PFOA in animals and human tissues, concerns are increasing about the harmful effects of PFOA on kidney function. The aim of this study is to investigate PFOA effects on the kidney of diabetics and non- diabetics guinea pigs.

MATERIALS AND METHODS

Ethical Approval

Ethical approval was granted through the local committee of the animal care and use at the College of Veterinary Medicine in the University of Baghdad (Number 828 at 9/4/2023) before starting this study.

Animals

The experimental animal model selected for this study was *Cavia porcellus* guinea pigs. Forty male guinea pigs about 12-14 week of age with range weight 500-550 g, were obtained from the animal house of College of Veterinary Medicine, University of Baghdad. A standard diet of commercial pellets, vegetables, vitamin C and tap water were available. The animals apparently healthy and kept under hygienic environment at 22 ± 4 °C in air-conditioned room, a relative humidity of $50\pm10\%$, and the light system was 12/12 h. light/dark cycle (22, 23). The air of the place was continuously changed by the ventilation vacuum (24). The place was cleaned every three days to avoid any stress and all animals were observed daily for clinically apparent signs of disease or injury.

Chemicals

Perfluorooctanoic acid (PFOA), 95% purity, CAS No. 335–67-1 and alloxan monohydrate 98%, CAS No. 2244-11-3 were purchased from Sigma-Aldrich (Saint Louis, USA). Creatinine kit was obtained from SPINRACT (Spain) and normal saline 0.9% was purchased from Marksans pharma Ltd. (India). Xylazine and ketamine were purchased from Kepro company.

Induction of Diabetes in Guinea Pigs

Following overnight fasting, guinea pigs were injected intraperitoneally (IP) with 200 mg/kg of alloxan monohydrate in 24 h. intervals for three days, respectively in order to induce diabetic and maintain the increasing blood sugar levels in the experimental diabetic guinea pigs. Blood glucose test was performed before and after the injection as described in (26, 27) with modification. Following restraint of the animal, a blood drop from the ear is placed on the strips, and the sugar is measured with a glucometer. Diabetes mellitus was induced in twenty guinea pigs represented in Group 2 and Group 4, respectively. Guinea pigs with fasting blood glucose concentrations over 200 mg/dL were considered as diabetic (28) and involved in this study.

Experimental Design

The experimental animals (40 male guinea pigs) were divided randomly and equally into 4 groups. Group 1 (G1) was represented as a negative control treated with DW. 1 mL orally for 4 weeks. Group 2 (G2) induced diabetic male guinea pigs using alloxan monohydrate served as a positive control. Alloxan induce hyperglycemia which can be sustained for less than month. The sub-lethal toxicity of PFOA dose was calculated below the literature reported LD50 200 mg/kg in guinea pigs (25). Non-diabetic animals in Group 3 (G3) received 100 mg/kg BW of PFOA. Group 4 (G4) diabetic male guinea pigs received 100 mg/kg BW of PFOA orally by using stomach gavage. The duration of the experiment was 4 weeks.

Samples and Laboratory Tests

The first blood collection from the heart was performed immediately before the 1st dosing and then animals in each group had blood collecting every week after exposure at 1, 2, 3 and 4 weeks. After manual restraint of guinea pigs, blood samples (2.5 mL) were collected from each animal by cardiac puncture. Blood was deposited into tubes without anticoagulant then, blood samples were centrifuged at 3000 rpm for 15 min (29). The serum samples were kept in polyethylene Eppendorf tubes at -20 °C (30) which were used for assessing creatinine concentrations.

Histopathological Examination

After the completion of dosing for 4 weeks, guinea pigs were euthanized by using an overdose of ketamine (95 mg/mL) with xylazine (5 mg/mL, 1.5 mL/kg BW) (31) and then necropsies. Samples for histopathology collected from the kidney and kept in 10% formalin (32). The samples were processed for paraffin embedding. Then, sectioning was performed using microtomy. Finally, the sections were stained by hematoxylin and eosin (H&E). The slides were examined as described by (33). All the micro-pathological changes in treatment groups were assessed and compared with the control group.

Statistical Analysis

The data of the experiment were analyzed using the GraphPad Prism Statistical (version 8.0.2). Two-way ANOVA and Tukey's multiple comparison test were performed to evaluate significant differences among means

of the groups. The results were expressed as mean \pm stander errors and *P*≤0.05 was considered statistically significant (34).

RESULTS

Clinical Signs

Guinea pigs that exposed to PFOA represented by G3 and G4 showed signs of emaciation, hypoactivity and unhealthy hair appearance. Alloxan induces diabetes in G2 shows polyuria, polydipsia and excessive water drinking.

Serum Creatinine Concentration

Figure 1 illustrates serum creatinine concentrations in control and treated guinea pigs. There were no significant differences between positive control (G2) (1.02±0.05, 1.13±0.1), PFOA treated group (G3) (1.07±0.1, 1.02±0.09) and diabetic animals treated with PFOA (G4) (1.25±0.1, 1±0.1) compared with the negative control group (G1) (1.01±0.1, 0.97±0.08) after 1st and 2nd week of the experiment. After the 3rd and 4th week of treatment, the results displayed a significant (P < 0.05) increase in serum creatinine levels in positive control (G2) (1.46±0.1, 2.46±0.2), PFOA treated group (G3) (1.46±0.3, 2.45±0.09) and diabetic animals treated with PFOA (G4) (1.5±0.1, 2.66±0.2) respectively, compared with the negative control group (G1) (1.18±0.1, 1.18±0.1). There were no significant differences between PFOA treated group (G3) and diabetic animals treated with PFOA (G4) after the 3rd and 4th weeks of the experiment.

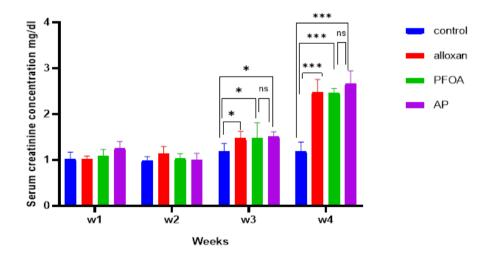

Figure 1. Serum creatinine concentrations in the control, alloxan induced diabetic, treatment animals with PFOA at 100 mg/kg BW and diabetic guinea pigs exposed to PFOA at 100 mg/kg BW during the experimental period of 4 weeks, n=10, * P < 0.05

Histopathological Findings of Kidney

To study the histopathological alterations of PFOA in normal and diabetic male guinea pigs, tissue sections from the kidney were examined microscopically to determine any changes following PFOA toxicity.

The first group (control negative group) shows no noticeable lesions (Figure 2). The second diabetic (control positive group) shows infiltration of inflammatory cells and

hemorrhage (Figure 3 A) with dilation of Bowman's space and sloughing of renal tubules (Figure 3 B). Guinea pig's kidney that treated orally with 100 mg/kg BW of PFOA (G3 and G4) shows necrotic changes with sloughing in the tubular epithelium lining, glomerular atrophy, vacuolar degeneration, infiltration of inflammatory cells (Figure 4 A, B, Figure 5 A-C). In addition, formation of hyaline casts in the renal tubular lumen (Figure 4 B).

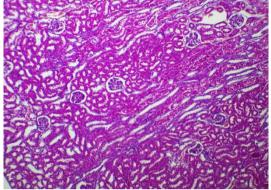

Figure 2. Histopathological section of male guinea pig kidney (G1, negative control) following 4 weeks shows normal histological appearance (H&E, 10×)

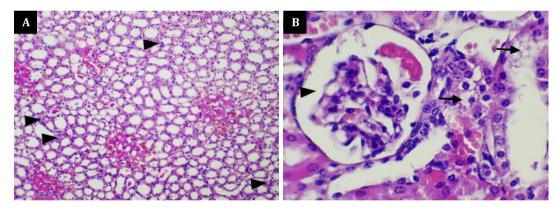

Figure 3. Histopathological sections of diabetic male guinea pig kidney (G2, positive control) following 4 weeks showing **(A)** infiltration of inflammatory cells (arrowheads) and hemorrhage (H&E, 10×), **(B)** dilation of Bowman's space (arrowhead), degeneration (arrows) with sloughing of renal tubules (H&E, 40×)

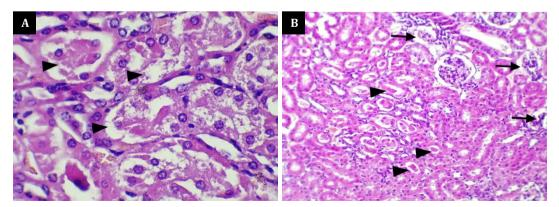

Figure 4. Histopathological sections of guinea pig kidney treated orally with 100 mg/kg/BW of PFOA (G3) following 4 weeks showing (**A**) necrotic changes with sloughing in the tubular epithelium lining (arrow head) (H&E, 40×), (**B**) glomerular atrophy (arrows), infiltration of inflammatory cells and hyaline casts present in the tubular lumen (arrowhead) (H&E, 20×)

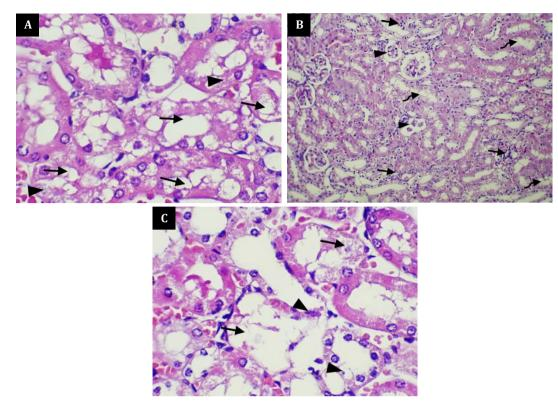

Figure 5. Histopathological section of diabetic male guinea pig kidney treated orally with 100 mg/kg BW of PFOA (G4) following 4 weeks showing **(A)** sever necrosis (arrowhead), vacuolar degeneration (arrows) and renal tubules damage (H&E, $40\times$), **(B)** infiltration of mononuclear cells (arrow), sever atrophy of glomerular tuft (arrowhead) with vacuolar degeneration (curved arrows) (H&E, $40\times$), **(C)** extensive areas of necrosis and sloughing of renal tubular lining (arrows), vacuolar degeneration and fragment nucleus of cells undergoing necrosis (arrowheads) (H&E, $40\times$)

DISCUSSION

This study investigates the renal histopathological changes associated with creatinine levels following oral gavage of sub-lethal dose of PFOA in diabetic and nondiabetic guinea pigs. Our results revealed that PFOA lead to rose in serum creatinine levels as show in Figure 1. These results are in accordance with (35, 36) which demonstrated that PFOA causes renal impairment and significant elevation of creatinine concentrations. Moreover, a study showing elevation concentrations of serum creatinine at dose 0.05 mg/kg of PFOA in rats (37). Furthermore, the presence of PFOA in the water at concentrations of (30 mg/L) for a period of 30 days in Nile tilapia (Oreochromis niloticus) caused a considerable rise in creatinine levels (38). PFOA caused alterations in renal microvascular endothelial-cell permeability by increasing production of reactive oxygen species (ROS) (39). When the oxidation processes of reactive oxidative species are stronger than the antioxidant response within the cell, the oxidative stress will occur (40).

In addition, diabetic rats treated with perfluorooctanoic acid showed extensive kidney damage with marked fibrosis and inflammation of glomerular mesangial cell due to disturbance metabolisms of amino acids and purines (41). Epigenetic alterations which promote expression of fibroblast activation markers were reported in kidney tissues of mice exposed to PFOA (42)

The non-significant differences between non-diabetic group (G3) and diabetic group (G4) that both toxicated with PFOA indicated that PFOA is responsible for increasing creatinine concentrations with or without development of diabetes.

Several reports indicated the pathological effects of alloxan in renal tissues. Alloxan treated mice that caused kidney damage and degeneration to proximal and distal convoluted tubules and degeneration in glomerulus with increased capsular space (43). These results are in accordance with the current study in diabetic guinea pigs following the injection by alloxan monohydrate 200 mg/kg BW. Earlier it was reported that PFOA caused necrotic alteration in epithelial lining of renal tubules with accumulation of eosinophilic substance in tubular lumen in albino rats at dose 20-40 mg/kg BW by intragastric intubation daily for month (44). Exposure to PFOA changed numerous pathways that related to kidney diseases, including induction of oxidative stress, peroxisome proliferator activated receptor pathway, inflammatory pathway, autophagy pathway and DNA methylation (45). Moreover, the main nephrotoxicity mechanism in fish treated with 0.2 mg/kg PFOA was mediated by the oxidative damage and production of ROS (46). In addition,

to increased production of free radicals, disturbance in serum lipid and glucose concentrations following PFOA exposure in guinea pigs was reported (47).

The histopathological changes in the kidney such as necrosis, diffuse vacuolar degeneration and glomerular atrophy following PFOA administration (100 mg/kg BW, daily for 4 weeks) were related strongly with serum creatinine elevation (Figure 1). In fish, PFOA exposure influence on both the excretory and hemopoietic parts of the kidney with dilated glomerular capillary bed and loss of typical folding pattern (48). Furthermore, different doses of PFOA (0.05, 0.1, 0.5, and 1 mg L⁻¹) for 7, 14, and 21 days lead to swelling of mitochondria, hydropic endoplasmic reticulum and vacuolization in zebrafish kidney (49). PFOA also has been identified as a kidney carcinogenic that may have significant effects on public health for many individuals exposed to this widespread and extremely persistent chemical worldwide (50). It is believed that PFOA induces kidney carcinogenesis by activation signaling pathway of Peroxisome proliferator-activated receptors $(PPAR\alpha)$ (51, 52). Another hypothesis supposed that PFOA induced epithelial-mesenchymal transition in the kidney by increasing the expression of genes correlated with epithelial-mesenchymal transition with promotion of cell migration (53).

In vitro studies are recommended to well-known the impact of long-term PFOA exposure on the kidney including the toxicological information and mechanism of toxicity under stressed conditions (54, 55)

In conclusion, after 4 weeks, positive associations of PFOA with serum creatinine, have been observed in nondiabetic and diabetic guinea pigs exposed to PFOA. Furthermore, PFOA lead to disturbances in the kidney performance and nephrotoxicity in diabetic and nondiabetic animals.

ACKNOWLEDGEMENTS

N/A

CONFLICT OF INTEREST

The authors declare no conflict of interest.

REFERENCES

- Feng J, Soto-Moreno EJ, Prakash A, Balboula AZ, Qiao H. Adverse PFAS effects on mouse oocyte in vitro maturation are associated with carbon-chain length and inclusion of a sulfonate group. Cell Prolif. 2023;56(2):e13353. 10.1111/cpr.13353
- Kumar R, Whelan A, Cannon P, Sheehan M, Reeves L, Antunes E. Occurrence of emerging contaminants in biosolids in northern Queensland, Australia. Environ. Pollut. 2023;330:121786. 10.1016/j.envpol.2023.121786
- Teaf CM, Garber MM, Covert DJ, Tuovila BJ. Perfluorooctanoic acid (PFOA): environmental sources, chemistry, toxicology, and potential risks. Soil Sediment Contam. 2019;28(3):258-273. 10.1080/15320383.2018.1562420
- Sinclair GM, Long SM, Jones OA. What are the effects of PFAS exposure at environmentally relevant concentrations? Chemosphere. 2020;258:127340. 10.1016/j.chemosphere.2020.127340

- Du D, Lu Y, Li Q, Zhou Y, Cao T, Cui H, et al. Estimating industrial process emission and assessing carbon dioxide equivalent of perfluorooctanoic acid (PFOA) and its salts in China. Sci. Total Environ. 2023:161507. 10.1016/j.scitotenv.2023.161507
- Liu D, Yan S, Wang P, Chen Q, Liu Y, Cui J, et al. Perfluorooctanoic acid (PFOA) exposure in relation to the kidneys: A review of current available literature. Front. Physiol. 2023;14:1103141. 10.3389/fphys.2023.1103141
- Wang Q, Ruan Y, Lin H, Lam PK. Review on perfluoroalkyl and polyfluoroalkyl substances (PFASs) in the Chinese atmospheric environment. Sci. Total Environ. 2020;737:139804. 10.1016/j.scitotenv.2020.139804
- Pan Y, Zhang H, Cui Q, Sheng N, Yeung LW, Sun Y, et al. Worldwide distribution of novel perfluoroether carboxylic and sulfonic acids in surface water. Environ Sci Technol. 2018;52(14):7621-7629. 10.1021/acs.est.8b00829
- 9. Panieri E, Baralic K, Djukic-Cosic D, Buha Djordjevic A, Saso L. PFAS molecules: a major concern for the human health and the environment. Toxics. 2022;10(2):44. 10.3390/toxics10020044
- Savoca D, Pace A, Arizza V, Arculeo M, Melfi R. Controlled uptake of PFOA in adult specimens of Paracentrotus lividus and evaluation of gene expression in their gonads and embryos. Environ Sci Pollut Res Int. 2023;30(10):26094-26106. 10.1007/s11356-022-23940-7
- Putri S, Ilyas M. Diabetes mellitus among workers exposed to perfluorooctanoic acid. Indonesian J Comm Occup Medicine. 2021;1(2):107-103. 10.53773/ijcom.v1i2.10.107-13
- 12. Huang MC, Dzierlenga AL, Robinson VG, Waidyanatha S, DeVito MJ, Eifrid MA, et al. Toxicokinetics of perfluorobutane sulfonate (PFBS), perfluorohexane-1-sulphonic acid (PFHxS), and perfluorooctane sulfonic acid (PFOS) in male and female Hsd: Sprague Dawley SD rats after intravenous and gavage administration. Toxicol. Rep. 2019;6:645-655. 10.1016/j.toxrep.2019.06.016
- Gleason JA, Cooper KR, Klotz JB, Post GB, Van Orden G. Health-based maximum contaminant level support document: perfluorooctanoic acid (PFOA). New jersey drinking water quality institute, Trenton, NJ, USA. 2017.
- Fenton SE, Ducatman A, Boobis A, DeWitt JC, Lau C, Ng C, et al. Perand polyfluoroalkyl substance toxicity and human health review: current state of knowledge and strategies for informing future research. Environ. Toxicol. Chem. 2021;40(3):606-630. 10.1002/etc.4890
- European Food Safety Authority (EFSA). Perfluorooctane sulfonate (PFOS), perfluorooctanoic acid (PFOA) and their salts. Scientific opinion of the panel on contaminants in the food chain. EFSA J. 2008;6(7):653. 10.2903/j.efsa.2008.653
- Forsthuber M, Kaiser AM, Granitzer S, Hassl I, Hengstschläger M, Stangl H, et al. Albumin is the major carrier protein for PFOS, PFOA, PFHxS, PFNA and PFDA in human plasma. Environ. Int. 2020;137:105324. 10.1016/j.envint.2019.105324
- 17. Bartholomeus A. Procedural review of health reference values established by enHealth for PFAS. Australia: Department of Health, 2016. 36 p.
- Forsthuber M, Kaiser AM, Granitzer S, Hassl I, Hengstschläger M, Stangl H, et al. Albumin is the major carrier protein for PFOS, PFOA, PFHxS, PFNA and PFDA in human plasma. Environ. Int. 2020; 137:105324. 10.1016/j.envint.2019.105324
- Steenland K, Fletcher T, Savitz DA. Epidemiologic evidence on the health effects of perfluorooctanoic acid (PFOA). Environ. Health Perspect. 2010;118(8):1100-1108. 10.1289/ehp.0901827
- Brønnick KM. Potential health Effects of Per-and Poly-fluoroalkyl Substances. Research works of students, Latvia, Rīga Stradiņš University, Faculty of Medicine. 2022.
- Margolis R, Sant KE. Associations between exposures to perfluoroalkyl substances and diabetes, hyperglycemia, or insulin resistance: a scoping review. J Xenobiot. 2021;11(3):115-129. 10.3390/jox11030008
- 22. Al-Juburi LI, AL-Sammarraae IA. The protective role of Salmonella typhimurium-whole sonicated killed antigen and syzygium aromaticum extract on the histopathological changes against its

infection in rabbits. Iraqi J. Vet. Med. 2022;46(2):12-19. 10.30539/ijvm.v46i2.1399

- 23. Assumaidaee AA, Ali NM, Fadhil AA. Effect of vitamin e as α -tocopherol acetate on mercuric chloride-induced chronic oxidoreductive stress and nephrotoxicity in rats: Iraqi J. Vet. Med. 2019;43(2):98-108. 10.30539/iraqijvm.v43i2.538
- Surour MA, Ramadhan SJ, Khudair KK. Effect of phosphatidylcholine on dyslipidemia and atherogenic index in high fructose exposed rats. Iraqi J. Vet. Med. 2022; 46(2):20-28. 10.30539/ijvm.v46i2.1404
- Kennedy GL, Butenhoff JL, Olsen GW, O'Connor JC, Seacat AM, Perkins RG, et al. The toxicology of perfluorooctanoate. Crit. Rev. Toxicol. 2004;34(4):351-384. 10.1080/10408440490464705
- Akunneh W, Aduema W. The effects of the leaf extracts of vernonia amygdalina, ocimum gratissimum and phyllanthus amarus on blood glucose level of alloxan-induced diabetic guinea pigs. LOJ Med. Sci. 2018;2(1):000127. 10.32474/LOJMS.2018.02.000127
- Ibrahim BR, Khalil LW, Salih LA. Investigation of pomegranate seed oil effects on the renal function in alloxan-induced diabetic male rabbits. Iraqi J. Sci. 2021:1843-1849. 10.24996/ijs.2021.62.6.10
- Aslan M, Ozcan F, Kucuksayan E. Increased small dense LDL and decreased paraoxonase enzyme activity reveals formation of an atherogenic risk in streptozotocin-induced diabetic guinea pigs. J. Diabetes Res. 2013.1;2013.10.1155/2013/860190
- Mohammed RJ, Al-Samarraae IA. Investigating the effect of three antigens of *Citrobacter freundii* on rabbit's immune response. Iraqi J. Vet. Med. 2021;045(1):56-62. 10.30539/ijvm.v45i1.1043
- Shareef AB, Luaibi OK. Clinical and biochemical profile of Iraqi local breed cows during pregnancy and early lactation. Iraqi J. Vet. Med. 2020 28;44(E0):51-56. 10.30539/ijvm.v44i(E0).1021
- Liu S, Li S, Wang B, Lin X, Wu Y, Liu H, et al. Scleral cross-linking using riboflavin UVA irradiation for the prevention of myopia progression in a guinea pig model: blocked axial extension and altered scleral microstructure. PloS One. 2016;11(11):e0165792. 10.1371/journal.pone.0165792
- Yousif RR, Rabee FO. Anatomical and histological study of kidney, ureter and urinary bladder in male guinea pig (Cavia porcellus). Iraqi J. Vet. Med. 2019;43(1):75-84. 10.30539/iraqijvm.v43i1.476
- Bancroft JD, Gamble M. Theory and Practice of Histological Techniques. 6th ed. Philadelphia : Churchill Livingstone Elsevier; 2008. 744 p.
- Razook BR, Al-ani AN, Mahmood MM. Hematological picture of rabbits immunized with Pseudomonas aeruginosa. Iraqi J. Vet. Med. 2020;44(E0):64-68. 10.30539/ijvm.v44i(E0).1023
- 35. Jain RB, Ducatman A. Perfluoroalkyl acids serum concentrations and their relationship to biomarkers of renal failure: serum and urine albumin, creatinine, and albumin creatinine ratios across the spectrum of glomerular function among US adults. Environ. Res. 2019;174:143-151. 10.1016/j.envres.2019.04.034
- Cakmak S, Lukina A, Karthikeyan S, Atlas E, Dales R. The association between blood PFAS concentrations and clinical biochemical measures of organ function and metabolism in participants of the Canadian Health Measures Survey (CHMS). Sci. Total Environ. 2022;827:153900. 10.1016/j.scitotenv.2022.153900
- Takahashi M, Ishida S, Hirata-Koizumi M, Ono A, Hirose A. Repeated dose and reproductive/developmental toxicity of perfluoroundecanoic acid in rats. J Toxicol Sci. 2014;39(1):97-108. 10.2131/jts.39.97
- Abdel-Gawad FK, Khalil WK, El-Kady AA, Waly AI, Abdel-Wahhab MA. Carboxymethyl chitosan modulates the genotoxic risk and oxidative stress of perfluorooctanoic acid in Nile tilapia (*Oreochromis niloticus*). J. Saudi Soc. Agric. Sci. 2016;15(1):57-66. 10.1016/j.jssas.2014.04.005
- 39. Stanifer JW, Stapleton HM, Souma T, Wittmer A, Zhao X, Boulware LE. Perfluorinated chemicals as emerging environmental threats to

kidney health: a scoping review. Clin J Am Soc Nephrol : CJASN. 2018;13(10):1479. 10.2215/CJN.04670418

- 40. Bonato M, Corrà F, Bellio M, Guidolin L, Tallandini L, Irato P, et al. PFAS environmental pollution and antioxidant responses: an overview of the impact on human field. Int. J. Environ. Res. Public Health. 2020;17(21):8020. 10.3390/ijerph17218020
- Gong X, Yang C, Hong Y, Chung AC, Cai Z. PFOA and PFOS promote diabetic renal injury in vitro by impairing the metabolisms of amino acids and purines. Sci. Total Environ. 2019;676:72-86. 10.1016/j.scitotenv.2019.04.208
- Rashid F, Ramakrishnan A, Fields C, Irudayaraj J. Acute PFOA exposure promotes epigenomic alterations in mouse kidney tissues. Toxicol. Rep. 2020;7:125-132. 10.1016/j.toxrep.2019.12.010
- Sharma B, Siddiqui M, Ram G, Yadav RK, Kumari A, Sharma G, Jasuja ND. Rejuvenating of kidney tissues on alloxan induced diabetic mice under the effect of Momordica charantia. Adv. Pharm. J. 2014;15:2014. 10.1155/2014/439158
- 44. Mohammed F, Tohamy A, Aita N. Toxicopathological and genotoxic potential of perfluorooctanoic acid administration in albino rats. Egypt. J. Comp. Pathol. Clin. Pathol. 2014; 27:1-17.
- Cui L, Zhou QF, Liao CY, Fu JJ, Jiang GB. Studies on the toxicological effects of PFOA and PFOS on rats using histological observation and chemical analysis. Arch. Environ. Contam. Toxicol. 2009;56:338-349. 10.1007/s00244-008-9194-6
- 46. Arukwe A, Mortensen AS. Lipid peroxidation and oxidative stress responses of salmon fed a diet containing perfluorooctane sulfonic-or perfluorooctane carboxylic acids. Comp. Biochem. Physiol. Part - C: Toxicol. Pharmacol. 2011;154(4):288-295. 10.1016/j.cbpc.2011.06.012
- Al-Aaraje ZK, Al-Saadi RN. Toxico-pathological effects of perfluorooctanoic acid (PFOA) in normal and diabetic male guinea pigs following oral exposure. J. Surv. Fish. 2023;10(3S):2906-2920.
- Manera M, Castaldelli G, Guerranti C, Giari L. Effect of waterborne exposure to perfluorooctanoic acid on nephron and renal hemopoietic tissue of common carp Cyprinus carpio. Ecotoxicol. Environ. Saf. 2022;234:113407. 10.1016/j.ecoenv.2022.113407
- Zhang H, Shen L, Fang W, Zhang X, Zhong Y. Perfluorooctanoic acidinduced immunotoxicity via NF-kappa B pathway in zebrafish (Danio rerio) kidney. Fish Shellfish Immunol. 2021;113:9-19. 10.1016/j.fsi.2021.03.004
- Shearer JJ, Callahan CL, Calafat AM, Huang WY, Jones RR, Sabbisetti VS, et al. Serum concentrations of per-and polyfluoroalkyl substances and risk of renal cell carcinoma. J Natl Cancer Inst. 2021;113(5):580-587. 10.1093/jnci/djaa143
- Stanifer JW, Stapleton HM, Souma T, Wittmer A, Zhao X, Boulware LE. Perfluorinated chemicals as emerging environmental threats to kidney health: a scoping review. Clin. J. Am. Soc. Nephrol. 2018;13,1479–1492. 10.2215/CJN.04670418
- 52. Wolf DC, Moore T, Abbott BD, Rosen MB, Das KP, Zehr RD, Lindstrom AB, et al. Comparative hepatic effects of perfluorooctanoic acid and WY 14,643 in PPAR- α knockout and wild-type mice.Toxicol. Pathol. 2008, 36, 632–639. 10.1177/0192623308318216
- Bartell SM, Vieira VM. Critical review on PFOA, kidney cancer, and testicular cancer. J Air Waste Manag Assoc. 2021;71(6):663-679. 10.1080/10962247.2021.1909668
- 54. Espartero LJ, Yamada M, Ford J, Owens G, Prow T, Juhasz A. Healthrelated toxicity of emerging per-and polyfluoroalkyl substances: Comparison to legacy PFOS and PFOA. Environ. Res. 2022;212:113431. 10.1016/j.envres.2022.113431
- Liu D, Yan S, Wang P, Chen Q, Liu Y, Cui J, et al. Perfluorooctanoic acid (PFOA) exposure in relation to the kidneys: A review of current available literature. Front. Physiol. 2023;14:1103141. 10.3389/fphys.2023.1103141

تأثير حمض بيرفلوروالأوكتانويك على وظائف الكلية في خنازير غينيا المصابة وغير المصابة بالسكري

زهراء كاظم شاكر'، سيتى نور فضيلة محسن'، رغد ناظم السعدي"

فرع الأمراض وامراض الدواجن، كلية الطب البيطري، جامعة كربلاء، كربلاء، `العراق، كلية الصيدلة، جامعة مارا التكنولوجية، ماليزيا، `فرع الأمراض وامراض الدواجن، كلية الطب البيطري، جامعة بغداد، بغداد، العراق

الخلاصة

حمض البير فلور وكتانويك (PFOA) هو مادة صناعية كيميائية فلورية خافضة للتوتر السطحي تستخدم على نطاق واسع في المنتجات التي تقاوم الزيت والحرارة والشحوم والبقع والماء. كما أنها تستخدم في إنتاج البوليمرات الفلورية الأخرى. المصادر الرئيسية للتعرض لحمض البير فلور وكتانويك هي من الماء والترب والز غذية حيوانية المنشأ (اللحوم والأسماك ومنتجات الألبان) . الهدف من هذه الدراسة هو تقييم وظائف العلى بعد التعرض الفلورية الأخرى. المصادر الرئيسية للتعرض لحمض البير فلور وكتانويك هي من الماء والتربة والأغذية حيوانية المنشأ (اللحوم والأسماك ومنتجات الألبان) . الهدف من هذه الدراسة هو تقييم وظائف الكلى بعد التعرض الفموي للجرعة تحت القاتلة من حمض بير فلورو الأوكتانويك (PFOA) في خنازير غينيا المصابة بداء السكري وغير المصابة بالسكري. استمرت التجربة لمدة ٤ أسابيع ، وتم اختيار ٤ ذكرًا المحمون في النعرض الفموي للجرعة تعدم القاتلة من حمض بير فلورو الأوكتانويك (PFOA) في خنازير غينيا المصابة بداء السكري وغير المصابة بالسكري. استمرت التجربة لمدة ٤ أسابيع ، وتم اختيار ٤ ذكرًا المعن عشواني وتم تقسيمها إلى أربع مجموعات متساوية. كانت المجموعة الأولى (G1) بمثابة مجموعة السيطرة ٤ المجموعة الثلثية (G2) لمصابة بداء السكري بواسطة الألوكسان ، المجموعة الثلار (قال عشون المعادي للوعية المع من وزن الجسم عن طريق الفم / وعرض ألم في وينا بشكل عشواني وتم تقمر الحري المعرفي في المعام الإلوكسان ، المجموعة الرابعة (G2) تعرضت له CPOA) وعموم حما الثلي كمان ، المجموعة الرابعة (G2) تندين طريق أنم أيوميا. تم قياسما ولالعسان ، المجموعة الرابعة (G2) تعرضت له CPOA) من وزن الجسم عن طريق ألم / يوميًا. تم قياس الكريتينين في المصل والتي الريتين في المصل بشكل معنوي (C0) التي تعرضت له CPOA) من وزن الجسم عن طريق ألم راعيواني ورود و 200 وعاد متنا ورق ألفرن المعنون في المرض والعن والعالي وراد تركن ولي وراد تركين يولين في المل معنوي (C0) المعنوي وعرائ المعنوي ولي والمعان في المعروي ألموم والغول التبعين في المعان في المعوي ألت مع من المي وراع الأبي و من فرن (زالجس معن طريق ألم / يوميًا. الكر إلى G2) في معن طريق ألم والكلى زاد تركين الكي يعني معنوي (C0) وعر المعل وعرائ المعور الكري وطنك المعاون الكي من في المعان الكيوي ولي العرو الأبوي المعوي في مالع وطنا الطعان والبي في مع خلي الل